MD KHAZA

23/01/2024 10:48:44

78 Years Male

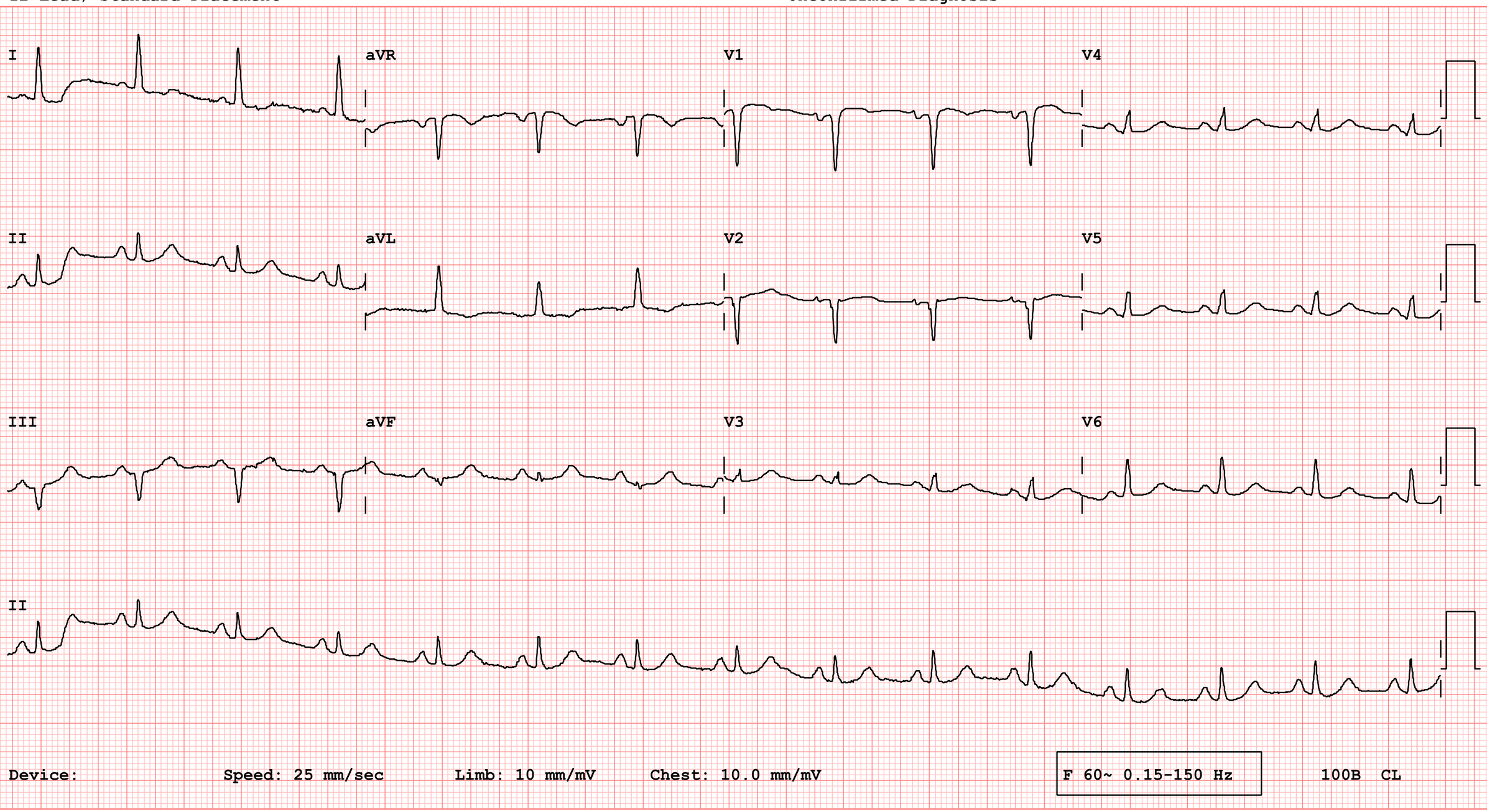
SRINIVASA HEART CENTRE,HNK,WGL.

Rate	86	. SINUS RHYTHM.....normal P axis, V-rate 50- 99
RR	698	. PROBABLE LEFT ATRIAL ENLARGEMENT.....P >50mS, <-0.10mV V1
PR	142	. INFERIOR INFARCT, OLD.....Q >35mS, II III aVF
QRSD	68	. PROBABLE ANTEROSEPTAL INFARCT, OLD.....Q >30mS & abn ST-T, V1-V2
QT	356	. LATERAL LEADS ARE ALSO INVOLVED.....lat Q or ST-T abnormalities
QTcB	426	. BASELINE WANDER IN LEAD(S) I,II,III,aVR,aVF,V1,V2,V3,V4,V5,V6
QTcF	401	
--AXIS--		
P	71	
QRS	-8	
T	80	

- ABNORMAL ECG -

12 Lead; Standard Placement

Unconfirmed Diagnosis



Device: Speed: 25 mm/sec Limb: 10 mm/mV Chest: 10.0 mm/mV

F 60~ 0.15-150 Hz

100B CL P?